Abeljalil M...65 ANS; Dyspnée progressive chez un grand tabagique



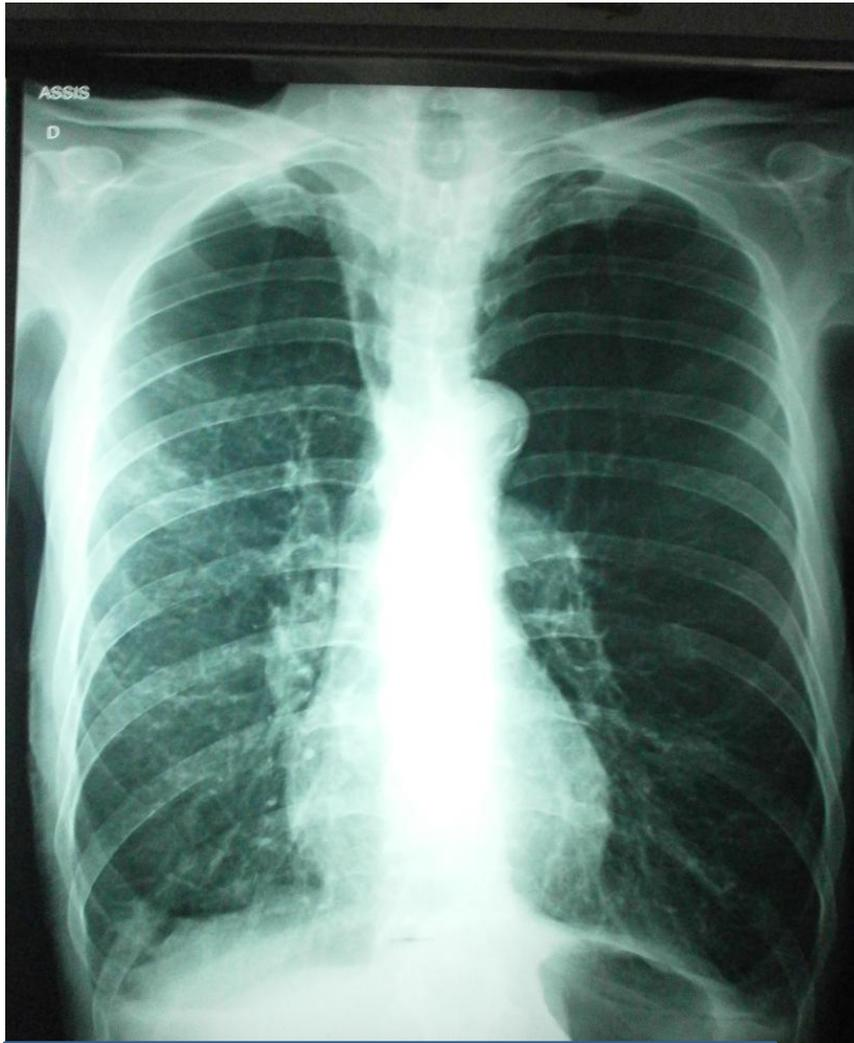

RX THORAX:

Image para trachéale droite??

RX thorax 24/9/14

Hernie médiastinale antérieur

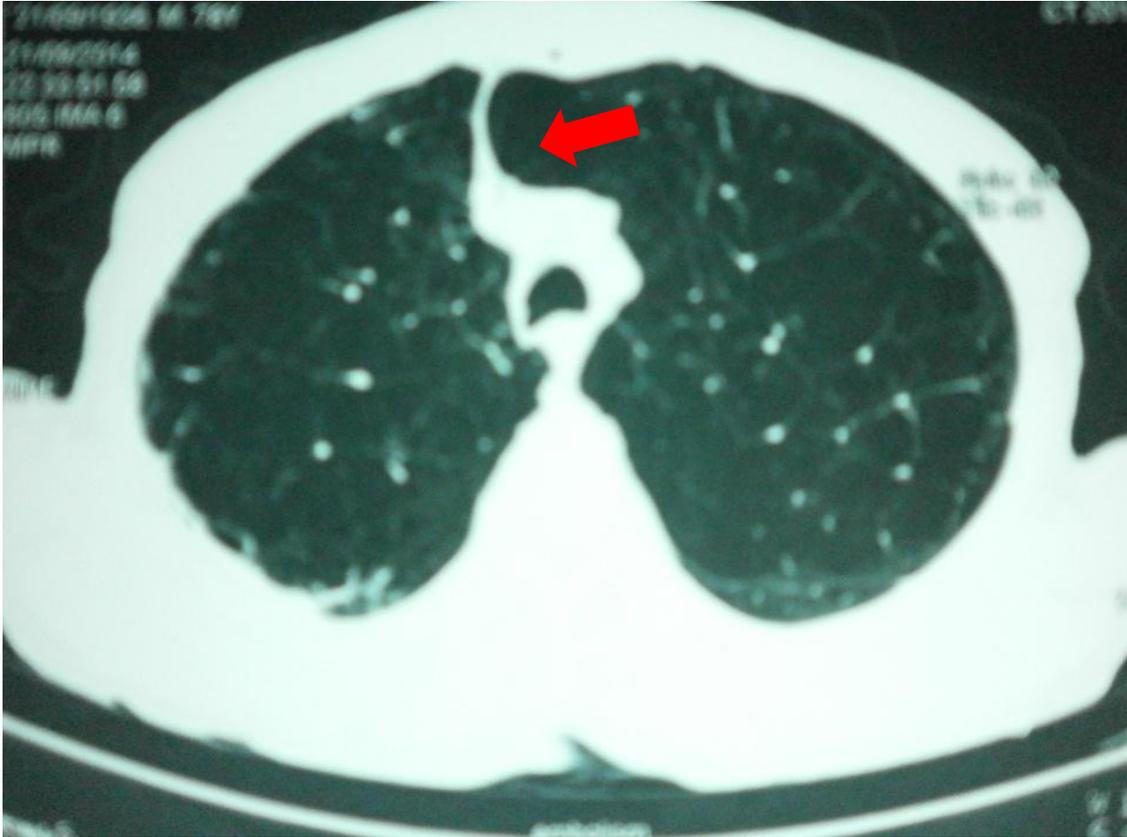

Image en sabre ;caractéristique de la maladie emphysémateuse